0011127705700	O. F. D. D.		•	CASE	REFORT	A	Ngu	4617	
COUNTY OF LOS AND	APPAREN	ACC.	IDENT					<u> </u>	EPARTMENT OF CORONEI case NO 2013-08211
	:	rity, Media Inte	rest, Multiple D	eaths, Victin	n of Crime		5418B	647	скурт 205
LAST, FIRST MIDDLE DOE #240	, JOH	N	A Kal	NONE METHOD MANAGEMENT CONTRACTOR	, ,	AKA	0.7		# 240
ADDRESS PLEASE SEE						CITY		STATE	ZIP
SEX RACE APPEARS CAUCASI MARK TYPE	DOB AN MARK LO	413 4	71 in. 173 lbs.	UNKNOW	UNKNOW	TEETH ALL NATURAL TEETH	FACIAL HAIR UNKNOWN	ID VIEW No	CHARRED
NOK PLEASE SEE CA	SE NOTE	s.	ADDRESS			CITY		STATE	ZIP
RELATIONSHIP		PHONE 1 DL ID	STATE	NOTIFIED BY				DATE	TIME
ID METHOD								······································	
LA#	M	AIN#	CII#	F	Bl#	MILITA	ARY#	РОВ	
PLEASE SEE CAS		S.		REL	ATIONSHIP	PHON	Ē	DATE	TIME
PLACE OF DEATH / PLAC	E FOUND		OR LOCATION CULES STREE	T, WEST OF	CONSTIT	TUTION	CITY SANTA CI	_ARITA	zip 91355
PLACE OF INJURY STREET		AT WORK DAT	TE TIME 1/30/2013 15:25	HERO	ON OR ADDRESS CULES STREET	ET, WEST OF C	ONSTITUTIO	N, SANTA C	ZIP 91355
	TIME 15:38 FICER	t t	R PRONOUNCED BY AIN HITCHCOCK	PHONE		RT NO.	N/	OTIFIED BY	NO
LASD SANTA CL TRANSPORTED BY ASHLEY JAIME	ARITA -	DEPUTY KELLY	(661) 25	55-1121		236-0645-470	DATE	11/30/201	TIME
FINGERPRINTS?	No	CLOTHING	Yes	4. 	PA RPT	No		MORTUARY	
MED. EV.	No	INVEST, PHOTO #	44		SEAL TYPE	NOT SEALEI)	HOSP RPT	No
PHYS. EV. SUICIDE NOTE	No	EVIDENCE LOG GSR NO	No	~~	PROPERTY?	Yes		HOSP CHART	No
SYNOPSIS	No THE REP	··· . ··	ATION, THE DEC	EDENT IS A W		269436 APPROXIMA3		PF NO.	CATI HODAV
11/30/2013 AT AP AN UNSAFE SPE DRIVER LOST CO DIRECTION. THI POST. THE FORC DIRECTION. TH AND DEPUTIES I FIRE DEPARTME DEATH. THE DE AND THERE ARE	PROXIM ED IN TH ONTROL E VEHICL E OF TH E PASSEL FROM TH ENT ARRI RIVER W ENO SIGN	ATELY 1525 HOLE #1 EASTBOUN OF THE VEHICLI LE THEN STRUCI OSE COLLISION: NGER SIDE OF TE E LOS ANGELES VED ON-SCENE. AS ALSO DETERI	JRS, THE DECDE D LANE ON HERG E, AND THE VEHI C A SIDEWALK A S CAUSED THE V HE VEHICLE THE SHERIFT'S DEPA ON SATURDAY MINED DEAD AT	NT WAS A PAS CULES STREE CLE PARTIAL ND THE DRIV EHICLE TO SE IN STRUCK A RTMENT-SAN 11/30/2013 A3	SSENGER IN T, APPROAC LY SPUN AR ER'S SIDE OI PIN 180 DEGE TREE AND T ITA CLARITY I 1538 HOUR CORONER'S	A PORSCHE C. HING CONSTIT OUND, AND B THE VEHICLE REES, AND IT C HE VEHICLE B A AND FIREFIG S, CAPTAIN HI	ARRERA GT FUTION. FOR EGAN TO TR STRUCK A CONTINUED FURST INTO I HTERS FROM TCHCOCK FR	THAT WAS T R UNKNOWN AVEL IN A SO FREE AND TI TO TRAVEL I FLAMES. 91 I THE LOS A ROM ENG156	RAVELLING AT REASONS, THE DUTHEAST HEN A LIGHT N AN EASTERLY WAS CALLED NGELES COUNTY
KRISTY MOČKAC 191917	KEN	AU		INVESTIGATO	מד אכ	12/1/2013 ME 22:55		<u></u>	12/02/13
			FORM#3 NAR	RATIVE TO F	OFFOMS 🔼	1			



County of Los Angeles, Department of Coroner Investigator's Narrative



Case Number: 2013-08211 Decedent: DOE #240, JOHN

Information Sources:

(1) Los Angeles Sheriff's Department-Santa Clarita (661)255-1121 Deputy Kelly #404532 Report #013-16236-0645-470

Investigation:

On Saturday 11/30/2013 at 1801 hours, Officer Castillo from the Los Angeles Sheriff's Department-Homicide called the Los Angeles County Medical Examiner Coroner's Office to report an accidental death of 2 males, unknown age and race, that were involved in a traffic collision. I assigned this case # to the passenger, and the coroner's case # for the other decedent, the driver, is 2013-08210. On Saturday 11/30/2013 at 1840 hours, I assigned both cases to me. I arrived on-scene at 1950 hours and I cleared the scene at 2145 hours. There are no charges pending and there are no signs of foul play.

Location:

The traffic collision occurred and the decedent died on Hercules Street, West of Constitution, Santa Clarita CA, 91355.

Informant/Witness Statements:

The following information is preliminary pending further investigation by the handling law enforcement agency.

I spoke with Deputy Kelly at the scene, and he told me the following:

On Saturday 11/30/2013 at approximately 1525 hours, the driver was driving a red Porsche Carrera GT with California license plate #7CCY590 at an unsafe speed, approximately 100+mph, in the #1 eastbound lane on Hercules Street approaching Constitution. For unknown reasons, the driver lost control of his vehicle, and the vehicle partially spun around, and began traveling in a southeast direction. The vehicle then struck a curb, and the driver's side of the vehicle struck a tree and then a light post. The force of those collisions caused the vehicle to spin 180 degrees and continue in an easterly direction. The passenger side of the vehicle then struck another tree and burst into flames. 911 was called at 1531 hours and Firefighters from the Los Angeles County Fire Department arrived on-scene. On Saturday 11/30/2013 at 1538 hours, Captain Hitchcock from ENG156 determined death for both the driver and the passenger. There are no charges pending.

Scene Description:

The traffic collision occurred on Hercules Street, west of Constitution in Santa Clarita. Hercules Street is a major thoroughfare that runs east and west through an industrial area. There are 2 lanes of travel in each direction, and a center lane separating the eastbound lanes from the westbound lanes. The north side was bordered by a bicycle lane, then a sidewalk, and then a brush and tree covered embankment leading up to a parking lot for businesses. The south side was bordered by a bicycle lane, then a brush and tree covered embankment leading down to a parking lot for businesses. Hercules Street had a slight curve west of where the traffic collision occurred with a slight incline. It was dry and well lit with natural sun light at the time of the traffic collision. There were curved skid marks leading from the #1 eastbound lane into the #2 eastbound lane onto the south side embankment. There were multiple miscellaneous pieces of vehicle debris across all 4 lanes and into the parking lot on the south side of Hercules Street.

Located on the top of the south side embankment was sheared off cement light pole. Located south of the central portion of the downed light pole was a broken tree. Located a few feet east of the end of the sheared light pole was the red Porsche Carrera GT with California license plate #7CCY590. The vehicle was located on all 4 of its wheels with the front of the vehicle facing

AM



County of Los Angeles, Department of Coroner Investigator's Narrative



Case Number: 2013-08211 Decedent: DOE #240, JOHN

east and the rear of the vehicle facing south. Part of the passenger side was resting against another broken tree. The vehicle was totaled with major traffic collision damage all around, and it appeared that the vehicle was almost split in half. The majority of the vehicle was also charred. The decedent was located lying supine in the passenger seat.

Evidence:

I did not collect any evidence regarding this case.

Body Examination:

The decedent is a white male, approximately 40 years old with an unknown hair color and length, unknown eye color, and it is unknown if he had any facial hair. He has all of his upper and lower natural teeth. No scars or tattoos were noted. The decedent was wearing remnants of a black T-shirt, a pair of black jeans, and a pair of gray boxer briefs. The decedent was located lying supine in the passenger seat. The top of his head was facing west. His right arm was bent at the elbow with his right hand in the air, parallel with the central portion of his torso. His left arm was bent at the elbow with his left hand on the ground, just above the other decedent's head. Both of his legs were bent at the knees with both of his feet resting on the passenger floorboard. I was unable to see which direction they were pointing. The decedent was charred and in a pugilistic stance. His right wrist was fractured and his left arm was fractured. Rigor mortis and lividity were not observed.

Identification:

The decedent cannot be positively identified visually. The decedent is probably Paul William Walker IV with a DOB of 09/12/1973. Please see case notes for further information

Next of Kin Notification:

On Saturday 11/30/2013 at an unknown time,	the decedent's father and
, the decedent's mother, we	ere tentatively notified of their son's death. When
spoke with	over the phone, they both confirmed
this information.	, , ,

Tissue Donation:

Due to the extent of the injuries, the decedent is not viable candidate for tissue donation.

Exam Notification:

There are no exam notifications regarding this case.

KRISTY MCCRACKEN #491917

SUPERVISOR

Date of Report

PRELIMINARY EXAMINATION REPORT - FIELD

DEPARTMENT OF CORONER

AMBIENT #2 OF TIME TIME TIME TIME TIME TIME TIME TIME	1) OE #340, 1) OE #340, THERMOMETER #
DESCRIPTION AS TO WHERE REMAINS FOUND AND CONTACT MATERIAL LYING SUPPLY SEGIT	
R R R R R R R R R R R R R	RIGOR MORTIS TIME OBSERVED NECK FLEXION ANTERIOR POSTERIOR RT LATERAL LT LATERAL LT LATERAL HIP SHOULDER KNEE ELBOW ANKLE WRIST

AUTOPSY REPORT

No.

2013-08211

WALKER IV, PAUL WILLIAM

I performed an autopsy on the body of the DEPARTMENT OF CORONER

Los Angeles, California			DECEMBER	3, 2013	O800 HOUR	RS	
			(Date)		(Time)		
From the anatomi	e findings and j	pertinent hi	story I ascrib	e the death to	:		
A) COMBIN	ED EFFECTS	OF TRA	JMATIC AN	O THERMAL	INJURIES		
DUE TO, OR AS A CONSEQUE	NCE OF					170,721,000,000,000	
B)							
DUE TO, OR AS A CONSEQUE	NCE OF						
C)							
DUE TO, OR AS A CONSEQUE	NCE OF				***************************************		***************************************
D)							

Anatomical Summary:

I. Extensive thermal injuries.

OTHER CONDITIONS CONTRIBUTING BUT NOT RELATED TO THE IMMEDIATE CAUSE OF DEATER

- A. Diffuse charring of the skin with sparing of the back, buttocks, and feet.
- B. Fractures of the right distal radius and ulna, likely heat related.
- C. Epidural clotting, right-sided.
- D. Scant soot present within the trachea.
- II. Multiple traumatic injuries.
 - A. Left mandible fracture.
 - B. Left clavicle fracture.
 - C. Left humerus fracture.
 - D. Multiple rib fractures.
 - E. Multiple pelvic fractures.
 - F. Nondisplaced spinal fracture at the level of T6.

AUTOPSY REPORT

No.

2013-08211

WALKER IV, PAUL WILLIAM

Page 2

CIRCUMSTANCES:

See Investigator's Report Form #3.

EXTERNAL DESCRIPTION:

The body is identified by toe tags and is that of an adult male. The body weighs 173 pounds, measures 71 inches and is well-built, muscular and fairly well-nourished. The body shows extensive thermal burns with diffuse charring. The upper extremities show pugilistic-type posturing with fractures of the distal radius and ulna that appear to be heat-related. The fractured ends show charring due to thermal injuries. There is exposure of the skull and exposure of muscle on the torso and extremities.

The head is normocephalic. Most of the hair is burned and hair color cannot be determined. Examination of the eyes reveals clouded corneas. Eye color cannot be determined. The oronasal passages are unobstructed. There is tongue protrusion from the mouth. Upper and lower teeth are present. The neck is straight and without hypermobility. There is no chest deformity. The abdomen is flat. The genitalia are those of an adult male. Examination of the back reveals skin spared of charring at the lower back and buttocks. There is also sparing of charring of both feet.

TRAUMATIC INJURIES:

- 1. Left mandible fracture.
- 2. Left clavicle fracture.
- 3. Left humerus fracture.
- 4. Multiple rib fractures:
 - a. Left anterior lateral ribs 3 through 6; right posterior lateral ribs 3 through 5; right lateral ribs 9-10.
- 5. Multiple pelvic fractures, more prominent on the right side.
- 6. Nondisplaced spinal fracture at the level of T6, with a faint focal ¼ inch spinal cord contusion. There is surrounding prevetebral hemorrhage.

AUTOPSY REPORT

Vο.

2013-08211

WALKER IV, PAUL WILLIAM

Page 3

NECK:

The neck organs are removed en bloc with the tongue. There is no edema of the larynx. Both hyoid bone and larynx are intact and without fractures. No hemorrhage is present in the adjacent throat organs, investing fascia, strap muscles, thyroid or visceral fascia. There are no cervical prevertebral fascial hemorrhages. The cervical spine is examined by palpation and reveals no fractures or dislocations. The tongue when sectioned shows no trauma. The trachea is opened longitudinally and reveals scant soot present and a mild amount of frothy fluid.

CHEST/ABDOMINAL CAVITY:

Both pleural cavities contain no fluid or adhesions. The lungs are well-expanded. The subcutaneous fat of the abdominal wall measures 1.5 cm. The organs of the abdominal cavity have a normal arrangement and none are absent. There is no fluid collection. The peritoneal cavity is without evidence of peritonitis.

SYSTEMIC AND ORGAN REVIEW

CARDIOVASCULAR SYSTEM:

The aorta is elastic and of even caliber throughout with vessels distributed normally from it. The thoracic and abdominal aorta are without atherosclerosis. There is no tortuosity or widening of the thoracic segment. There is no dilation of the lower abdominal segment. No aneurysm is present. Within the pericardial sac there is a minimal amount of serous fluid. The heart weighs 425 grams and has a normal configuration. The right ventricle is 0.3 cm thick and the left ventricle is 1.3 cm thick. The intraventricular septum is 1.3 cm thick. The chambers are normally developed and are without mural thrombosis. The valves are thin, leafy and competent. is no endocardial discoloration. There are no lesions of the myocardium. There is no abnormality of the apices of the papillary musculature. There are no defects of the septum. The great vessels enter and leave in a normal fashion. The coronary ostia are patent. There is a normal pattern of coronary artery distribution. There is

AUTOPSY REPORT

No.

2013-08211

WALKER IV, PAUL WILLIAM

Page 4

no atherosclerosis of the major coronary arteries. No focal endocardial valvular or myocardial lesions are seen. The blood within the heart and large blood vessels is liquid.

RESPIRATORY SYSTEM:

Mild bloody fluid is found in the upper bronchial passages. The mucosa appears unremarkable. The lungs are subcrepitant. The right lung weighs 850 grams. The left lung weighs 1000 grams. The visceral pleura are smooth and intact. The parenchyma shows bilateral pulmonary hemorrhage diffusely. The pulmonary vasculature is without thromboembolism.

GASTROINTESTINAL SYSTEM:

The esophagus is intact throughout. The stomach is not distended. It contains 30 cc of brown gastric material. The mucosa is unremarkable. Portions of tablets and capsules cannot be discerned in the stomach. The small intestine and colon are opened along the anti-mesenteric border and are unremarkable. The appendix is present. The pancreas occupies a normal position and is unremarkable.

HEPATOBILIARY SYSTEM:

The liver weighs 1675 grams, is of average size and is red-brown. The capsule is intact and the consistency of the parenchyma is soft. The cut surface is smooth. There is a normal lobular arrangement. The gallbladder is present. The wall is thin and pliable. It contains 5 cc of bile and no calculi.

URINARY SYSTEM:

The left kidney weighs 175 grams. The right kidney weighs 175 grams. The kidneys are normally situated and the capsules strip easily revealing surfaces that are smooth. The corticomedullary demarcation is preserved. The urinary bladder is unremarkable. It contains 150 cc of blood tinged urine.

AUTOPSY REPORT

No.

2013-08211

WALKER IV, PAUL WILLIAM

Page 5

GENITAL SYSTEM:

The prostate is without enlargement or nodularity.

HEMOLYMPHATIC SYSTEM:

The spleen weighs 200 grams and is of average size. The capsule is intact. The parenchyma is dark-red. There is no increased follicular pattern. The lymph nodes throughout the body are small and inconspicuous. The bone density is not remarkable. The bone marrow of the rib and vertebra are unremarkable.

ENDOCRINE SYSTEM:

The thyroid is unremarkable. The parathyroid glands are not identified. The adrenals are unremarkable. The pituitary gland is unremarkable.

HEAD AND CENTRAL NERVOUS SYSTEM:

There is no subcutaneous or subgaleal hemorrhages in the scalp. The external periosteum and dura mater are stripped showing no acute fractures of the calvarium or base of the skull. There are no tears of the dura mater. There is caked, right-sided, epidural clotting. The clotting is maroon-colored and estimated to be 15 cc in quantity. In the region of the clotting, focal charring is seen on the inner table of the calvarium at the right temporal parietal junction.

The brain weighs 1525 grams. The leptomeninges are thin and transparent. A flattened convolutionary pattern is observed. Coronal sectioning demonstrates a uniformity of cortical gray thickness. The cerebral hemispheres are symmetrical. There is no softening, discoloration, or hemorrhage of the white matter. The basal ganglia are intact. Anatomic landmarks are preserved. Cerebral contusions are not present. The ventricular system is unremarkable without dilation or distortion. Pons, medulla and cerebellum are unremarkable. There is no evidence of uncal or cerebellar herniation. Vessels at the base of the brain have a normal pattern of distribution. There are no aneurysms. The cerebral arteries are without arteriosclerosis.

AUTOPSY REPORT

No.

2013-08211

WALKER IV, PAUL WILLIAM

Page ____6__

SPINAL CORD:

The entire cord is dissected revealing a faint focal contusion of the level of T6 as previously described.

HISTOLOGIC SECTIONS:

Representative sections from various organs are preserved in one storage jar in 10% formalin.

TOXICOLOGY:

Blood, liver tissue, stomach contents, urine and vitreous humor have been submitted to the lab. A traffic screen was requested.

PHOTOGRAPHY:

Photographs have been taken prior to the autopsy.

RADIOLOGY:

Multiple x-rays are obtained.

WITNESSES:

None.

DIAGRAMS USED:

Diagram Form #20 was used in the performance of the autopsy. The diagram is not intended to be a facsimile.

AUTOPSY REPORT

No.

2013-08211

WALKER IV, PAUL WILLIAM

Page ____7

OPINION:

The cause of death is combined effects of traumatic and thermal injuries. The manner of death is accident.

lava - 2. May

LAWRENCE NGUYEN, M.D.
DEPUTY MEDICAL EXAMINER

LN:sa/c D:12/03/13 T:12/24/13 12/31/13

DATE

COUNTY OF LOS ANGELES Autops MED GALVARE PUR PROPRIED TO THE	DEPARTMENT OF MEDICAL EXAMINER-CORONER
AUTOPSY CLASS: 🖈 A 🗋 B 🗍 C 📑 Examination Only D	
FAMILY OBJECTION TO AUTOPSY	8013-08211
Date: 12/3/13 Time: 08w Dr. Nyme. APPROXI-	J0-9 00E 240
FINAL ON: 12/3/13 By: 15-714 APPROXIMATE UNTERVAL BETWEEN (Print)	
DEATH WAS CAUSED BY: (Enter only one cause per line for A. B. C. and D)	
IMMEDIATE CAUSE:	All accommon
(A) Combined effects of transmatic and thermal injuries Rapid	Age: Gender: (Male)/ Female
DUE TO, OR AS A CONSEQUENCE OF:	PRIOR EXAMINATION REVIEW BY DME BY BODY TAG A CLOTHING
(B)	X-RAY (No) ☐ FLUORO
DUE TO, OR AS A CONSEQUENCE OF:	SPECIAL PROCESSING TAG MED. RECORDS AT SCENE PHOTOS (No.)
(C)	CASE CIRCUMSTANCES
DUE TO, OR AS A CONSEQUENCE OF:	☐ EMBALMED
(D)	DECOMPOSED >24 HRS IN HOSPITAL
OTHER CONDITIONS CONTRIBUTING BUT NOT RELATED TO THE IMMEDIATE CAUSE OF DEATH:	OTHER: (Reason)
	TYPING SPECIMEN
☐ NATURAL ☐ SUICIDE ☐ HOMICIDE	TYPING SPECIMEN TAKEN BY: NGWEN SOURCE: HEAPT X 2
ACCIDENT COULD NOT BE DETERMINED	TOXICOLOGY SPECIMEN
	COLLECTED BY: NGWYEN
How DID INJURY OCCUR? Anto (passenger) us. fixed object	HEART BLOOD STOMACH CONTENTS FEMORAL BLOOD VITREOUS
	TECHNIQUE (AFCAAL) BLOOD SPLEEN
WAS OPERATION PERFORMED FOR ANY COMPITION STATED ABOVE. FINE STATE	BLOOD KIDNEY
WAS OPERATION PERFORMED FOR ANY CONDITION STATED ABOVE: YES NO TYPE OF SURGERY:	☐ BILE ☐ ☐ ☐ ☐ ☐ ☐ ☐ ☐ ☐ ☐ ☐ ☐ ☐ ☐ ☐ ☐ ☐ ☐ ☐
	URINE 🔾
☐ ORGAN PROCUREMENT ☐ TECHNICIAN: ₩\(\frac{1}{2}\) UNK \(\frac{2}{2}\) NOT APPLICABLE	URINE GLUCOSE DIPSTICK RESULT: 4+ 3+ 3+ 1+ 0 TOX SPECIMEN RECONCILIATION BY:
WITNESS TO AUTOPSY DEVIDENCE RECOVERED AT AUTOPSY	HISTOLOGY
Item Description:	Regular (No)
	TOXICOLOGY REQUESTS
	FORM 3A: YES NO NO TOXICOLOGY REQUESTED
	SCREEN CC CH JOT CS CD
	☐ ALCOHOL ONLY ☐ CARBON MONOXIDE
	OTHER (Specify drug and tissue)
	REQUESTED MATERIAL ON PENDING CASES
	☐ POLICE REPORT ☐ MED HISTORY
	☐ TOX FOR COD ☐ HISTOLOGY
	☐ TOX FOR R/O ☐ INVESTIGATIONS ☐ MICROBIOLOGY ☐ EYE PATH. CONS.
	☐ RADIOLOGY CONS.
ļ	☐ CONSULT ON: ☐ BRAIN SUBMITTED
Jan 2 May	☐ NEURO CONSULT ☐ DME TO CUT
RESIDENT DME	☐ CRIMINALISTICS ☐ GSR ☐ SEXUAL ASSAULT ☐ OTHER
WHITE - File Copy CANARY - Forensic Lab PINK - Certification	

2013-08211

205

```
SCALP Charrod
EXTERNAL EXAM
                                             PERITONEUM
                                                                                       GALVARIUM Charting seen on sight BRAIN Wt (525 edema Per
    Sex ⋈
                                                 Fluid none
    Race
                                                 Adhes with
    Age
                                             LIVER Wt (675
                                                                                           Dura
                                                                                                    rynremarkable
                                                 Caps > incluse Kelly
    Height 71
                                                                                           Fluid
    Weight 173
                                                                                           Ventric
    Hair unk
                                                 Fibros - 2016
                                                                                           Vessels
                                                                                       Middle ears
Other Decideral Little
PITUITARY
    Eyes MAK
                                                 G B
    Sclera
                                                 Calc MULL
    Teeth promb
                                                 Bile ducts
    Mouth
                                             SPLEEN Wt 2007
    Tongue השוצאילושים
                                                 Color
                                                 Consist > unremarkable
    Nose
    Chest
                                                 Caps
                                                                                       SPINAL CORD
    Breasts
                                                                                        spinul contagion at TE revel
                                                 Malpig
    Abdomen
                                             PANCREASUNTEMARKABLE
                                             ADRENALS unremarkable
    Scar
    Genital o
                                              KIDNEYS Wt
                                                                                       TOXICOLOGY SPECIMENS
    Edema
                                                 R 175
                                                                                        blood, lever, write sc, vit
    Skin excessive thermal injuries
                                                    175
    Decub
                                                 Caps
HEART Wt. 425
                                                 Cortex
                                                                                       SECTIONS FOR
                          RV 0.7
    Pericard
                                                 Vessels
                                                                                       HISTOPATHOLOGY
    Hypert
                          LV 1.3
                                                 Pelvis
                                                                                        (1) Shorage jar
    Dilat
                          Septum (3
                                                 Ureter /
    Muscle > hardmarkable
                                             BLADDER 150 CL blood traged
                                              GENITALIA
                                                                                       MICROBIOLOGY
    Coronar & CAD
                                                 Prost yarana Kable
                                                 Testes
AORTA unremar Kable
                                                 Uterus
VESSELS
                                                 Tubes
                                                                                       DIAGRAMS単2の
LUNGS Wt
                                                 Ovar
                                                                                       X-RAYS (19)
                                             OESOPHAGUS UNTER CERTIFICATION
    R ESD
   L 1000
                                              STOMACH
   Adhes APAL
                                                 Contents 30 car brown
                                             DUOB & SM INT wrenwante
   Fluid
                                                                                       OTHER PROCEDURES
   Atelectasis
                                             APPENDIX @
                                             LARGE INT narcharkable
    Oedema
              pulmony henorthese, bilat
    Congest
                                             ABDOM NODES
    Consol
                                             SKELETON
                                                                                       GROSS IMPRESSIONS
    Bronchi
                                                 Spine Aucture TE
             5/0007
                                                                                          multiple thermal and
    Nodes
                                                                                               trannatic injuries
                                                 Rib Cage frx (CAL 3-4) (892 3-5) (8 L9-10
PHARYNX
TRACHEA scant sout present ; mild forthy fluid
                                                 Long bones & dyfel radius fulna (charred ends)
Pelvis fractures and knumerus
THYROID NO
                                                 Pelvis fractures
THYMUS
                                                 Mandible fracture (1891)
Light claude fracture
LARYNX narcharkable
HYOID wholmarkable
ABDOMINAL WALL FAT 1.5 cm
```

\Forms\AUTOPSY_CHECK_SHEET-#16.doc

Time

0800

Date

12/3/13

Deputy Medical Examiner



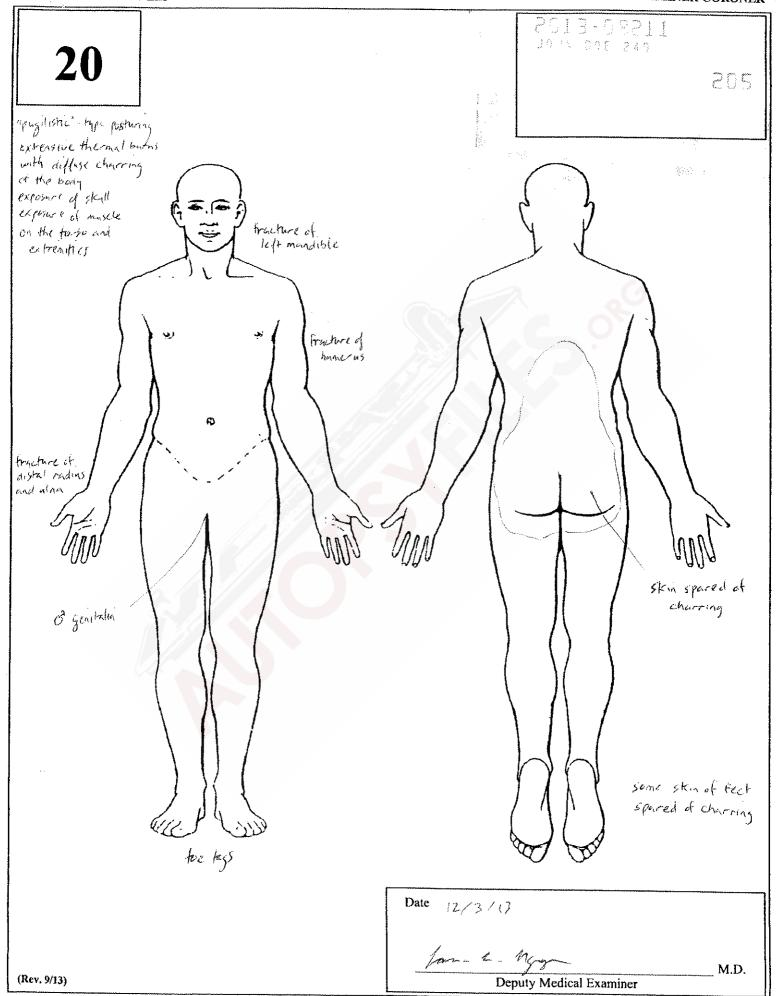

Department of Medical Examiner-Coroner, County of Los Angeles

FORENSIC SCIENCE LABORATORIES

1104 North Mission Road Los Angeles, CA 90033





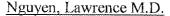

Deputy Medical Examiner 1104 North Mission Road Los Angeles, CA 90033 PendingTox

The following results have been technically and administratively reviewed and are the opinions and conclusions of the Analyst:

Coroner Case Number: 2013-08211 Decedent: WALKER IV, PAUL WILLIAM

SPECE	MEN SERV	ICE DRUG		RESULT		ANALYST		
Blood,	Heart							
	Alcohol-GC/FID-HS		Ethanol			Negative	M. Schuchardt	
	ELISA-Ir	mmunoassay	Cocaine and Metabolites			ND	T. Montero	
	ELJSA-Ir	nmunoassay	Marijuana:11-nor-Delta-9-Carboxy-THC			ND	T. Montero	
	ELISA-Ir	nmunoassay	Methamphetamine & MDMA			ND	T. Montero	
	ELISA-Ir	nmunoassay	Opiates: Codeine & Morphine			ND	T. Montero	
	ELISA-lı	nmunoassay	Opiates: Hydrocodone & Hydromorphone			ND	T. Montero	
EDTA	Blood							
		Monoxide-CO-Ox	Carboxyhemoglobin		14	% Saturation	O. Pleitez	
NOTE; The source of the EDTA Blood is from the Heart.								
Legen	d:	mg/dL	Milligram per Deciliter	QNS	Ouantity N	ot Sufficient		
g			, ,		•	Test Not Performed		
g%	Gram Percent	ND	Not Detected	ug	Micrograms			
Inc.	Inconclusive	ng/g	Nanograms per Gram	ug/g	Micrograms per Gram			
mg Milligrams ng/mL			Nanograms per Milliliter ug/ml. Mic		Microgram	licrogram per Milliliter		
In accor	In accordance with the Department's Evidence Retention Policy, the blood specimen(s) will be retained for one-year and all other specimens for six-months from Autopsy.							

Administratively reviewed by:

Daniel T. Anderson, M.S., FTS-ABFT, D-ABC Supervising Criminalist II TOXICOLOGY

(323) 343-0660 Danderson@coroner.facousty.gov

Report Date: Friday, December 20, 2013 Laboratory Accreditation: ASCLD/LAB-International Page 1 of 1